

《单词百科:neutrophils是什么意思?neutrophils怎么发音?neutrophils的解释和用法》

英语单词neutrophils是什么意思?neutrophils怎么读?neutrophils怎么发音?英语巴士为您整理了neutrophils的解释、用法、例句、词组等相关学习资料。下面跟小编一起来看看吧!



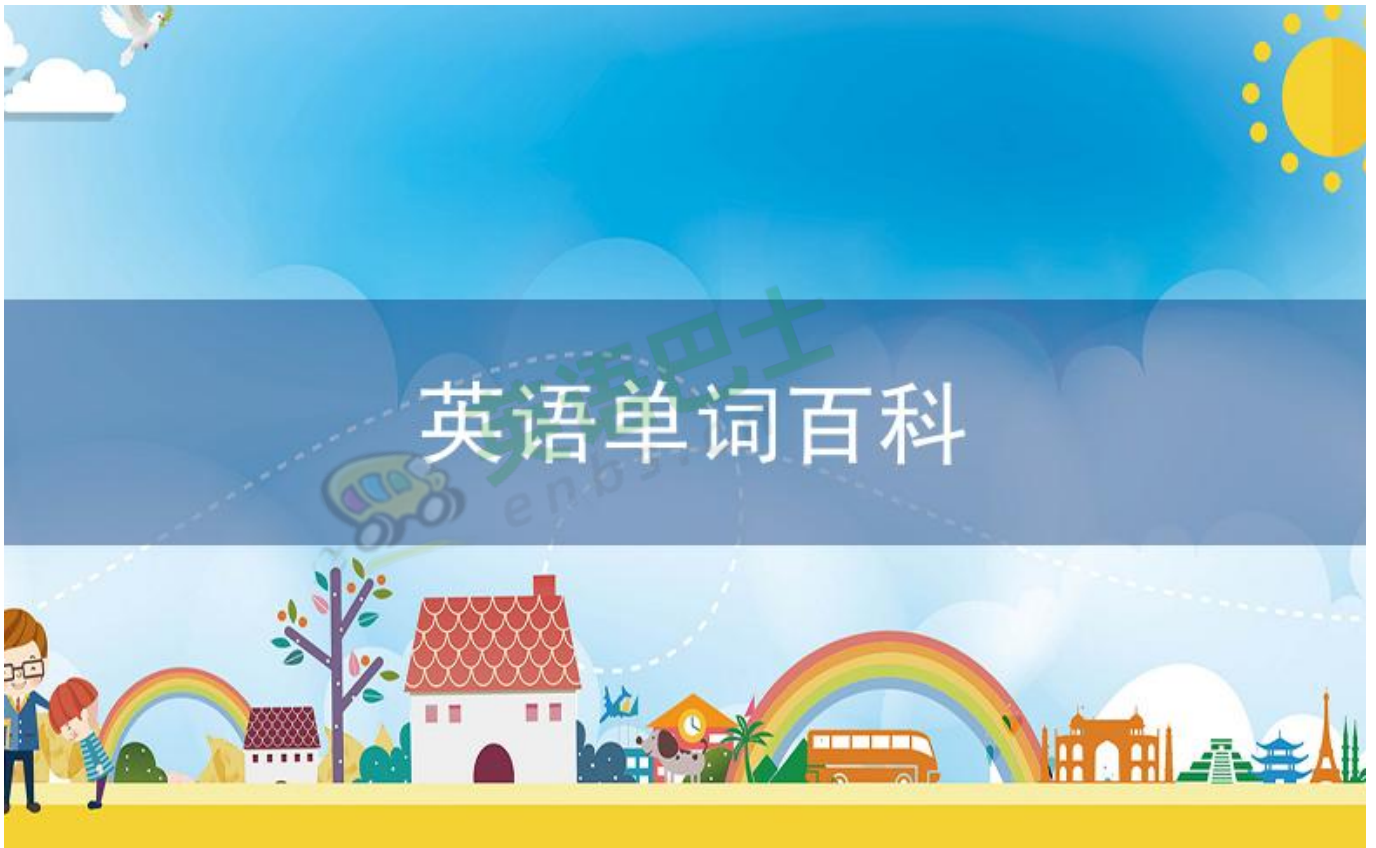

neutrophils怎么读

neutrophils的读音:[n'ju tr f lz]

neutrophils的意思

1、n.中性粒(白)细胞;嗜中性球;

neutrophils的双语例句

1、Hyaline casts were admixed with neutrophils.

玻璃品掺合了嗜中性粒细胞.

2、 Only after lengthy live cell imaging and biochemical studies it became clear how neutrophils make NETs.

中性粒细胞如何“织网”,看来只有通过冗长的活细胞成像和生化研究之后才能弄清楚.

3、 There are different types of white cells as neutrophils, lymphocytes, eosinophils, monocytes, basophils.

白细胞分多种,如嗜中性粒细胞、淋巴细胞、嗜酸性细胞、单核细胞和嗜碱粒细胞等.

4、 At high magnification, the alveolar exudate of mainly neutrophils is seen.

高倍镜下,可见以嗜中性粒细胞渗出为主的肺泡.

5、 Monocytes, neutrophils, and lymphocytes are present in some glomeruli.

一些肾小体中,可能存在单核细胞,嗜中性白细胞的淋巴细胞.

6、 At high power, gastric mucosa demonstrates infiltration by neutrophils . This is acute gastritis.

图示急性胃炎,高倍镜胃黏膜表现有中性粒细胞的浸润.

7、 At higher magnification , the overlying pseudomembrane at the left has numerous inflammatory cells, mainly neutrophils.

左边覆盖的假膜有很多的炎症细胞,主要是中性粒细胞.

8、 The inflammatory infiltrate is largely composed of plasma cells, lymphocytes, and macrophages. Rare neutrophils also seen.

参与炎性浸润的细胞主要有浆细胞、淋巴细胞和巨嗜细胞.
少数时候还可以看到中性细胞.

9、 Meanwhile, activated neutrophils could express human leukocyte antigen-DR and excite T lymphocytes to amplify the inflammation.

同时,激活的中性粒细胞可以表达人白细胞DR抗原,刺激T细胞,放大炎症.

10、 Neutrophils and monocytes serve as the major defense against invading bacteria and

fungi.

中性粒细胞及单核细胞是抵御细菌及真菌侵袭的主要力量.

11、 Normally these white blood cells called neutrophils help the body fight infection.

这种白细胞称为中性白细胞,正常情况下它们帮助人体战胜感染.

12、 If an inflamed region should be examined under the microscope masses of neutrophils would be seen.

假如将急性炎症部分置于显微镜下检查,可见到成对的嗜中性粒细胞.

13、 The team mixed bacteria with neutrophils taken from healthy volunteers and studied the results.

这一小组混合了细菌和来自健康志愿者的中性粒细胞,并研究结果.

14、 They also observed an increase in the number of immature neutrophils.

他们还观察到不成熟的嗜中性的白细胞数目增多.

15、 Neutrophils extend into and through the wall of the appendix in a case of acute appendicitis.

急性阑尾炎病例中,中性粒细胞弥漫浸润阑尾壁.

以上是英语巴士为您整理的neutrophils怎么读的相关信息,希望对大家有所帮助。查看更多关于neutrophils的用法、neutrophils的释义、neutrophils的相关详情请点击：<https://enbs.cn/neutrophils>