

《单词百科:tuberculous是什么意思?tuberculous怎么发音?tuberculous的解释和用法》

英语单词tuberculous是什么意思?tuberculous怎么读?tuberculous怎么发音?英语巴士为您整理了tuberculous的解释、用法、例句、词组等相关学习资料。下面跟小编一起来看看吧!



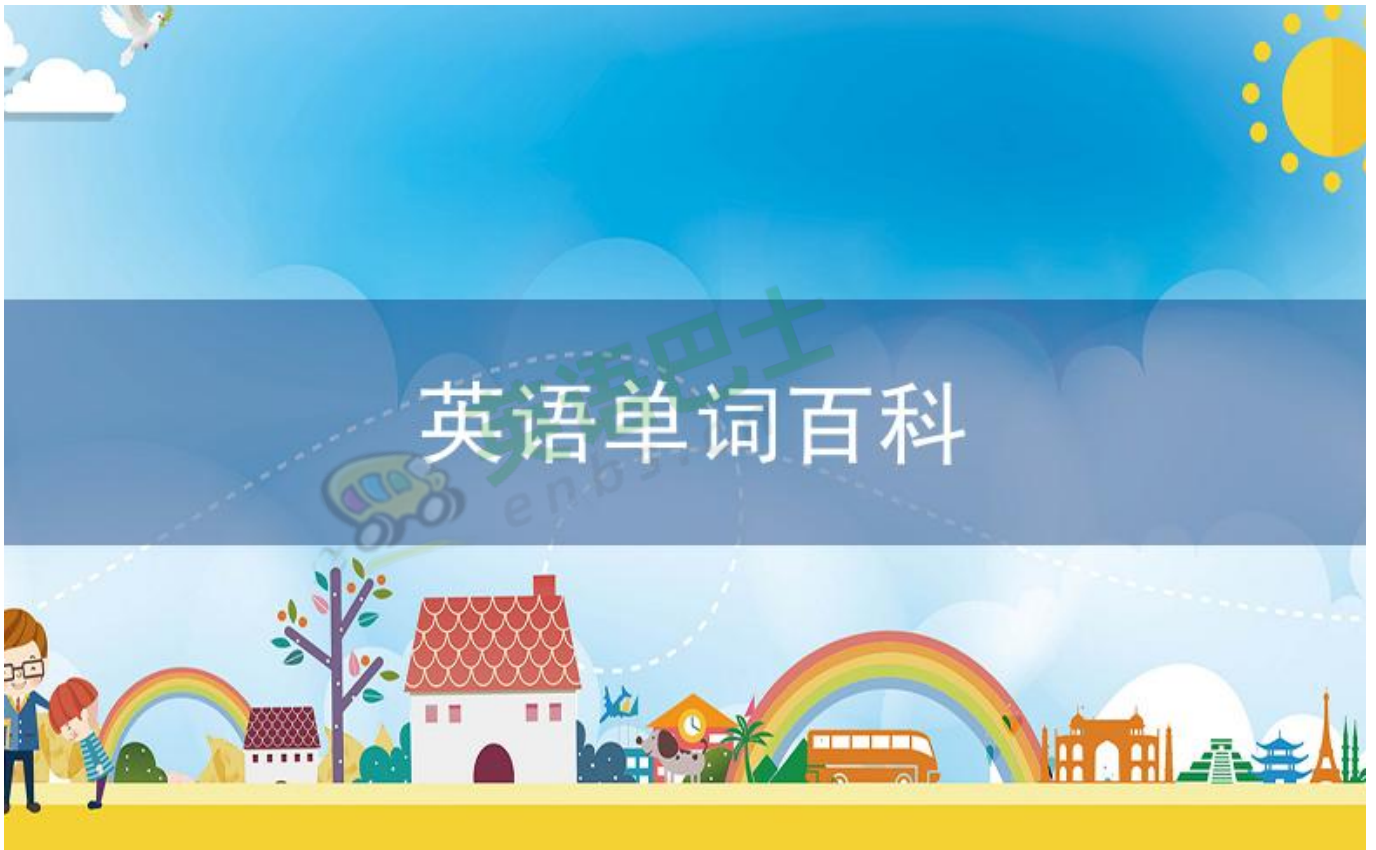

tuberculous怎么读

tuberculous的读音:[tju:'b :kj l s]

tuberculous的意思

1、adj.有结的，结节状的，患有结核病的;

tuberculous的近义词

1、tubercular adj.有小突起的，结节的，结核的;

tuberculous的双语例句

1、 Anti-tuberculous therapy was given and the patient afebrile.

病人在给予抗结核药物治疗后,发烧情形改善.

2、 Conclusion The aetiological diagnosis of tuberculous pericarditis and viral pericarditis is difficult.

结论结核性心包炎、病毒性心包炎病因诊断困难,心包切除除其治疗作用外,还有诊断价值.

3、 Objective To improve the diagnosis and treatment of constrictive tuberculous pericarditis (CTP).

目的通过分析结核性缩窄性心包炎 (CTP) 的临床特点、治疗与转归,以期提高CTP的诊疗水平.

4、 Methods Analyze the sonography of 90 non-tuberculous and 15 tuberculous epididymitis.

方法回顾分析经证实的90例非结核性附睾炎和15例结核性附睾炎的声像图特征.

5、 Purpose : To investigate the CT features of tuberculous pyelonephritis.

目的: 探讨结核性肾盂肾炎的CT表现及其特征.

6、 Tuberculous pyelitis showed deformed renal pelvis, filling defect and hydronephrosis.

结核性肾盂炎CT表现 为肾盂及部分肾盏变形、充盈缺损及积水征.

7、 Hemoptysis stopped spontaneously after conservative treatments and anti-tuberculous therapy.

在结多抗结核菌的药物治疗后,病患咳血自动缓解.

8、 Objective : To Study the treatment mechanism of Xiaoshui powder on tuberculous pleurisy.

目的: 研究消水散治疗结核性胸水的机制.

9、 Methods: Retrospectively analyze the MRI findings of 12 tuberculous meningitis.

方法: 回顾性分析12例结核性脑膜炎患者的MRI表现.

10、Tuberculous meningitis and cryptococcal meningitis were the two most common types of central nervous system infections.

结核性脑膜炎和隐球菌脑膜炎是两大类最常见的中枢神经系统感染.

11、Objective To explore the clinical characteristics and treatment tuberculous appendicitis.

目的探讨结核性阑尾炎的临床特征和治疗方法.

12、Tuberculous tenosynovitis is an uncommon extrapulmonary tuberculosis.

摘要结核性腱鞘炎是罕见的肺外结核病.

13、Objective : To study the MRI finding of tuberculous meningitis.

目的:分析结核性脑膜炎的MRI表现特征.

14、The patient received anti-tuberculous drug therapy and underwent external drainage.

她接受了抗结核药治疗和脑脊髓液引流手术.

15、Objective To report the experience of surgical treatment of tuberculous tracheobronchial stenosis.

目的报告结核性气管、气管狭窄的外科治疗经验.

以上是英语巴士为您整理的tuberculous怎么读的相关信息,希望对大家有所帮助。查看更多关于tuberculous的用法、tuberculous的释义、tuberculous的相关详情请点击：<https://enbs.cn/tuberculous>